X-Ray Summary Travel Sheet

Bad Spine
8/7/1954

1. 7/19/2019



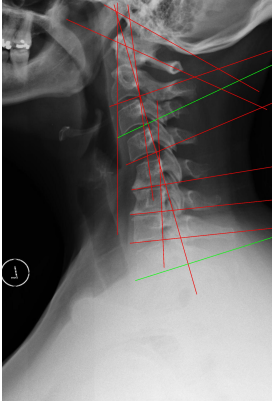

Initial X-ray

Lateral Cervical

2. 7/19/2019



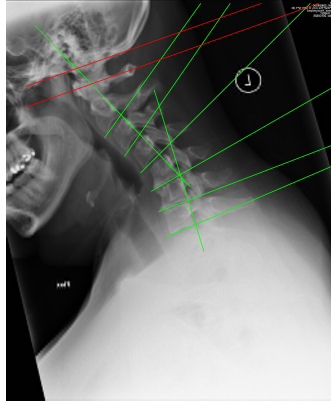

Initial X-ray

Lateral Cervical Flexion

3. 7/19/2019

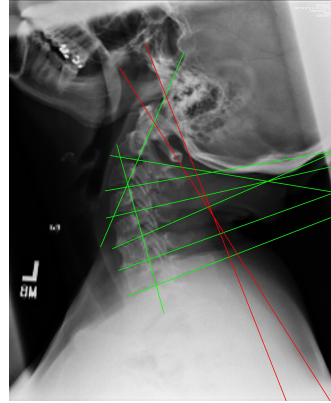

Initial X-ray

Lateral Cervical Extension

1. Disc Vertebra Height C2: 25.8%
Disc Vertebra Height C3: 25.0%
Disc Vertebra Height C4: 24.2%
Disc Vertebra Height C5: 12.1%
Disc Vertebra Height C6: 14.2%
Disc Vertebra Height C7: 25.8%
GWL relative to Cervical pivot point: .6 in.
C2 Vs Skull Base Line: 36.7°
C2 Vs Atlas Plane Line: 31.7°
Loss of Curve: 214% (Lordotic 8.6°, Kyphotic 13.6°)
P - C: 2,4,5,6,7
C2 Vs Gravitational Weight Line: 70.9°
Stress Vertebra: C2
2. Disc Vertebra Height C2: 25.6%
Disc Vertebra Height C3: 21.8%
Disc Vertebra Height C4: 20.5%
Disc Vertebra Height C5: 12.7%
Disc Vertebra Height C6: 7.3%
C2 Vs Skull Base Line: 24.4°
C2 Vs Atlas Plane Line: 24.3°
Flexion Angle: 26.8°
3. Disc Vertebra Height C2: 36.1%
Disc Vertebra Height C3: 21.5%
Disc Vertebra Height C4: 23.4%
Disc Vertebra Height C5: 10.7%
Disc Vertebra Height C6: 9.2%
C2 Vs Skull Base Line: 45.3°
C2 Vs Atlas Plane Line: 34.5°
Extension Angle: 38.8°

4. 7/19/2019

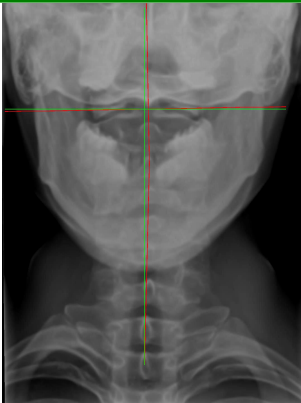

Right Initial X-ray Left

Initial X-ray

APOM neut.

5. 7/19/2019

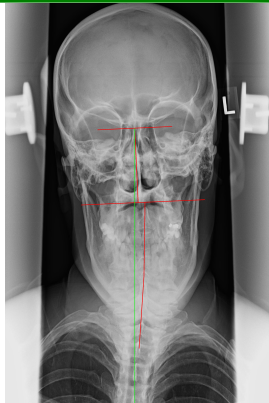

Right Initial X-ray Left

Initial X-ray

Nasium
Cervical/Thoracic

6. 7/19/2019

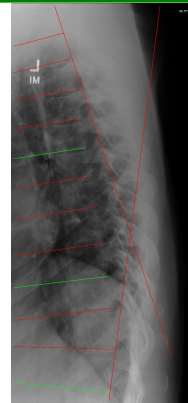

Initial X-ray

Lateral Thoracic

4. C0-C1 Lat. Flex. Angle: 4.5°
C1-C2 Lat. Flex. Angle: .5°
C2-C3 Lat. Flex. Angle: 1.1°
Left C1-C2 "overhang" margin: -.3 mm right
Right C1-C2 "overhang" margin: -1.3 mm right
5. Para-Odontoid Space: 0 mm left
Upper Angle: 0.13° left
Lower Angle: 3.3° right
CD Angle: 3° right
DUD Angle: 139.5° right
Meas. from mid-line: 605.4 mm right
6. Dorsal kyphosis T1-T12: 25.8°
Dorsal kyphosis T4-T12: 17.6°
7. Risser-Ferguson T8-T12: -24.2°
Cobb Angle T8-T12: -49.2°
Translation apex T8-T12 (T10): -14.4 mm
Translation T8-T12: -3.6 mm
Translation T1-L3: -7.3 mm
8. Disc Vert. Height T12: 20.9%
Disc Vert. Height L1: 27.9%
Disc Vert. Height L2: 33.6%
Disc Vert. Height L3: 29.7%
Disc Vert. Height L4: 34.5%
Disc Vert. Height L5: 31.5%
GWL relative to Lumbar pivot point: .5 in.
Loss of Curve: -80% (Hyperlordotic 63.4°)
P - C: 1
Ferguson's angle: 49.1°
Stress Vertebra: L3

7. 7/19/2019

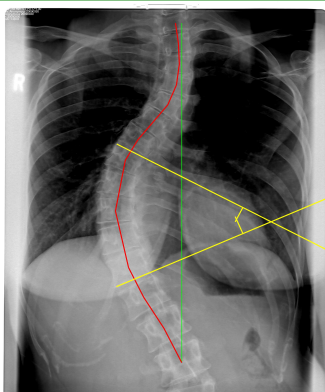

Right Initial X-ray Left

Initial X-ray

A/P Thoracic

8. 7/19/2019



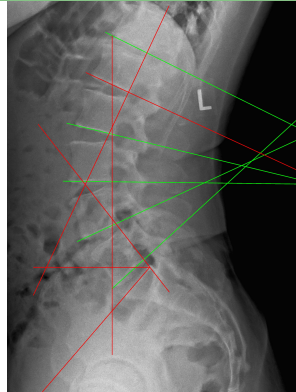

Initial X-ray

Lateral Lumbar

9. 7/19/2019



Initial X-ray

Lateral Lumbar Flexion

9. Lateral Lumbar Flexion notes:



X-Ray Summary Travel Sheet

Bad Spine
8/7/1954

10. 7/19/2019

Initial X-ray

Lateral Lumbar Extension

11. 7/19/2019



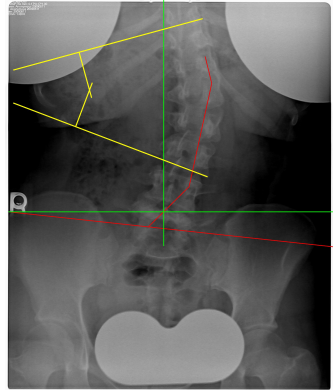

Right

Initial X-ray

A/P Lumbar

Left

12. 7/19/2019



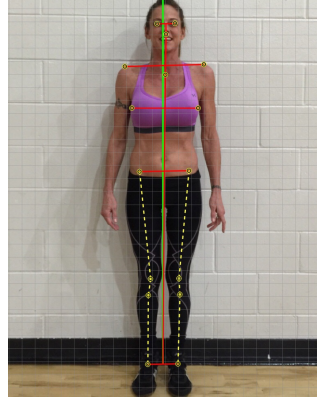

Initial X-ray

AP Front Posture

10. Lateral Lumbar Extension notes:

11. Stress Vertebra: L3
Hip Rotation: 6.1° left
Lumbo-Sacral Angle: 39.3° left
Lumbar-Dorsal Angle: 33.0° right
Risser-Ferguson T11-L3: 21.0°
Cobb Angle T11-L3: 35.9°
Translation apex T11-L3 (L1): 11.6 mm
Translation T11-L3: -.6 mm

12. AP Front Posture notes:

13. Left Lateral Posture notes:

14. PA Back Posture notes:

15. Right Lateral Posture notes:

13. 7/19/2019



Initial X-ray

Left Lateral Posture

14. 7/19/2019



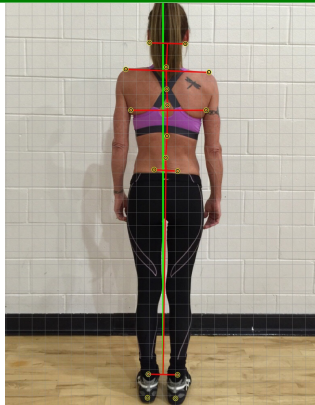

Initial X-ray

PA Back Posture

15. 7/19/2019



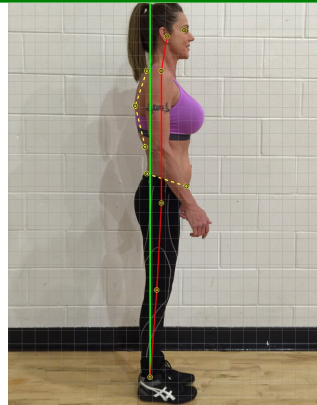

Initial X-ray

Right Lateral Posture